

ISSN 1300-4948 E-ISSN 2148-5607

THE TURKISH JOURNAL OF GASTROENTEROLOGY OFFICIAL JOURNAL OF THE TURKISH SOCIETY OF GASTROENTEROLOGY

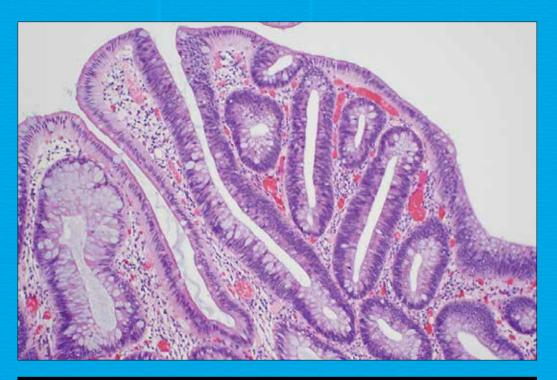

Hematoxylin and eosin staining showing tubulovillous adenoma

+ Indexed in PubMed/MEDLINE and Science Citation Index Expanded





www.turkjgastroenterol.org

Please read the editorial Prospective authors:

of this issue before submitting





EDITORS

Editor in Chief Hakan Şentürk

Associate Editors

Mehmet Arhan Ömer Başar Billur Canbakan Şahin Çoban Ahmet Danalıoğlu Ahmet Gürakar Tarkan Karakan Seyfettin Köklü Veysel Tahan

Past Editor in Chief

Cihan Yurdaydın

EDITORIAL BOARD

Ulus Salih Akarca Erdem Akbal Meral Akdoğan Hakan Akın Hikmet Akkız Akif Altunbaş Yusuf Bayraktar Fatih Beşişik Yavuz Beyazıt Mehmet Cindoruk İbrahim Doğan

INTERNATIONAL ADVISORY BOARD

Onur Baser, USA Ali Canbay, Germany Marc Giovannini, France Mouen Kashab, USA Anne Marie Lennon, USA Edouard Louis, Belgium Fuat H. Saner, Germany Erwin Santo, Israel Vikesh Singh, USA Timucin Taner, USA

Enver Dolar Abdülkadir Dökmeci Fuat Ekiz Selim Gürel Saadettin Hülagu Ramazan İdilman Abdurrahman Kadayıfçı Çetin Karaca Zeki Karasu Sabahattin Kaymakoğlu Erdem Koçak Aydın Şeref Köksal Necati Örmeci Ersan Özarslan Erkan Parlak Tuğrul Pürnak Murat Tuncer İlker Turan Ahmet Uygun Yücel Üstündağ Cihan Yurdaydın Osman Yüksel

Owner: On behalf of the Turkish Society of Gastroenterology, Necati Örmeci Responsible Manager: Hakan Şentürk



Publisher İbrahim KARA Publication Director Ali ŞAHİN Deputy Publication Directors Gökhan ÇİMEN Publication Coordinators Esra GÖRGÜLÜ Ebru MUTLU Betül ÇİMEN Saniye İNGİN Nihan GÜLTAN İrem Naz GÜVEL Dilşad GÜNEY Finance Coordinator Veysel KARA Project Coordinators Hakan ERTEN Zeynep YAKIŞIRER Project Assistant Muhammed SAYIN Graphics Department Ünal ÖZER Neslihan YAMAN Merve KURT

Contact

Address: Büyükdere Cad. No: 105/9 34394 Mecidiyeköy, Şişli, İstanbul-Turkey Phone: +90 212 217 17 00 Fax: +90 212 217 22 92 E-mail: info@avesyayincilik.com Yayın Türü Yerel Süreli Basım Tarihi Aralık 2014

Basım Yeri

ADA Ofset Matbaacılık Tic. Ltd. Şti., Litros Yolu 2. Matbaacılar S. E Blok No: (ZE2) 1. Kat Topkapı, İstanbul-Türkiye Telefon : +90 212 567 12 42



GASTROENTEROLOGY

Aims and Scope

The Turkish Journal of Gastroenterology is the double-blind peer-reviewed, open access, international publication organ of the Turkish Gastroenterology Society. The journal is a bimonthly publication, published on January, March, May, July, September, November and its publication language is English.

The Turkish Journal of Gastroenterology aims to publish manuscripts at the highest clinical and scientific level on original issues of gastroenterology and hepatology at the international level. The journal publishes original papers, review articles, case reports and letters to the editor on clinical gastroenterology and hepatology.

Editorial and publication processes of the journal are shaped in accordance with the guidelines of the international organizations such as the International Council of Medical Journal Editors (ICMJE), the World Association of Medical Editors (WAME), the Council of Science Editors (CSE), the Committee on Publication Ethics (COPE), the European Association of Science Editors (EASE).

The Turkish Journal of Gastroenterology is indexed in Science Citation Index Expanded and PubMed/MEDLINE.

The Turkish Journal of Gastroenterology financial expenses of the journal are covered by the Turkish Gastroenterology Society.

Permissions and Reprints

Permissions for reproduction of materials published and reprints in the Turkish Journal of Gastroenterology should be requested from the editorial office at tgd@tgd.org.tr.

Advertising

For requests concerning advertising, please contact the Publisher.

Publisher: AVES - İbrahim Kara

Address: Büyükdere Cad. 105/9 34394 Mecidiyeköy, Şişli, İstanbul, Turkey Phone: +90 212 217 17 00 Fax: +90 212 217 22 92 Web page: www.avesyayincilik.com E-mail: info@avesyayincilik.com

Instructions for authors

Instructions for authors are published in the journal pages and could be accessed at the web site of the journal www.turkjgastroenterol.org.

Material Disclaimer

Statements or opinions expressed in the manuscripts published in the Turkish Journal of Gastroenterology reflect the views of the author(s) and not the opinions of the editors, the editorial board and the publisher; the editors, the editorial board and the publisher disclaim any responsibility or liability for such materials.

The journal is printed on an acid-free paper.



Instructions to Authors

The Turkish Journal of Gastroenterology is the double-blind peerreviewed, international open-access publication organ of the Turkish Gastroenterology Society. The Turkish Journal of Gastroenterology publishes original papers, review articles, case reports and letters to the editor on clinical gastroenterology and hepatology. The journal is a monthly periodical and its publication language is English.

The Turkish Journal of Gastroenterology discourages the submission of more than one article dealing with related aspects of the same study. Review articles on selected clinical and basic topics of interest will be solicited by the editors. In exceptional cases, noninvited reviews may be considered for publication.

Editorial and publication processes of the journal are shaped in accordance with the guidelines of the international organizations such as the International Council of Medical Journal Editors (ICMJE), the World Association of Medical Editors (WAME), the Council of Science Editors (CSE), the Committee on Publication Ethics (COPE), the European Association of Science Editors (EASE)

The Turkish Journal of Gastroenterology will only evaluate manuscripts submitted via the journal's self-explanatory online manuscript submission and evaluation system, manuscripts submitted via any other medium will not be evaluated.

Manuscripts are published on the understanding that they are original contributions and do not contain data that have been published elsewhere or are under consideration by another journal. Meeting abstracts are not considered as duplicate publications but should be disclosed in the cover letter accompanying the manuscript.

Authors must obtain written permission from the copyright owner to reproduce previously published figures, tables, or any other material in both print and electronic formats. The original source should be cited within the references and below the reprinted material.

The Turkish Journal of Gastroenterology requires each submission to be accompanied by a Copyright Transfer Form, an Author Contributions Form and an ICMJE Form for Disclosure of Potential Conflicts of Interest.

Statements or opinions expressed in the manuscripts published in The Turkish Journal of Gastroenterology reflect the views of the author(s) and not the opinions of the editors, the editorial board or the publisher; the editors, the editorial board and the publisher disclaim any responsibility or liability for such materials.

The final responsibility in regard to the published content rests with the authors.

Each individual listed as an author should fulfil the authorship criteria recommended by the International Committee of Medical Journal Editors (Uniform Requirements for Manuscripts Submitted to Biomedical Journals. http://www.icmje.org). Individuals who contributed to the preparation of the manuscript but do not fulfil the authorship criteria should be acknowledged in an acknowledgments section, which should be included in the title page of the manuscript. If the editorial board suspects a case of "gift author-ship", the submission will be rejected without further review.

The Turkish Journal of Gastroenterology requires and encourages the authors and the individuals involved in the evaluation process to disclose any existing or potential conflicts of interests including financial, consultant, institutional and other relationships that might lead to bias or a conflict of interest.

A submitted manuscript will not be evaluated for publication until a conflict of interest disclosure is submitted. The disclosure should also be included in the main document before the reference list and in the cover letter. The following information must be provided:

- The author acting as the submission's guarantor and the corresponding author must be identified in the letter to the editor.
- Any financial or editorial assistance received to support the research and/or article should be cleared.
- Identification of any relationships that provided financial or editorial support for the study which may in potential cause competing interests for the submission.

The authors should state in the Materials and Methods section of the main text that experiments have been performed in compliance with the ethical principles of the assigned institutional board or national committee. Application or approval number/year for the study should also be indicated.

It is the author's responsibility to carefully protect the patients' anonymity and to verify that any experimental investigation with human subjects reported in the submission was performed with informed consent and following all the guidelines for experimental investigation with human subjects required by the institution(s) with which all the authors are affiliated with. For photographs that may reveal the identity of the patients, signed releases of the patient or of his/her legal representative should be enclosed.

When reporting experiments on human subjects, indicate whether the procedures followed were in accordance with the ethical standards of the responsible committee on human experimentation (institutional or regional) and with the Helsinki Declaration (JAMA 2000;284:3043-3049).

As part of submission of the manuscript, the correspondent author should send a short statement declaring that he/she accepts to undertake all the responsibility for authorship during the submission and review stages of the manuscript.

Originality, high scientific quality and citation potential are the most important criteria for a manuscript to be accepted for publication.

Manuscripts submitted to the journal will first go through a technical evaluation process where the editorial office staff will ensure that the manuscript is prepared and submitted in accordance with



the journal's guidelines. Submissions that don't conform the journal's guidelines will be returned to the submitting author with technical correction requests. Manuscripts that conform the journal's guidelines will be reviewed by at least 3 external peer reviewers during the evaluation process. The Editor in Chief is the final authority in the decision making process.

Authors of a paper accepted for publication in the Turkish Journal of Gastroenterology should be in consent of that editors could make corrections without changing the basic meaning of the text of the manuscript.

All submissions are screened by a similarity detection software. In case there is more than 20% similarity with existing studies, the paper is automatically rejected.

MANUSCRIPT PREPARATION

Manuscripts should be prepared in accordance with the ICMJE -Recommendations for the Conduct, Reporting, Editing and Publication of Scholarly Work in Medical Journals (updated in December 2014 – available at www.icmje.org).

Original Investigations and Reviews should be presented according to the guidelines: randomized study - CONSORT, observational study – STROBE, study on diagnostic accuracy - STARD, systematic reviews and meta-analysis PRISMA, nonrandomized behavioural and public health intervention studies - TREND.

Cover letter

A letter of submission must be included in all manuscripts, including revised manuscripts.

This letter may be used to emphasize the importance of the study or new significant points included to the revised manuscript. This letter can be typed or added to the relevant section of the online submission using copy/paste method. In the cover letter of each submission, the authors should briefly state the existing knowledge relevant to the study and the contributions their study make to the existing knowledge.

Title page

A separate title page should be submitted with all submissions and should include the title of the manuscript, name(s), affiliations and major degree(s) of the author(s) and source(s) of the work or study, a short title (running head) of no more than 50 characters. The name, address, telephone (including the mobile phone number) and fax numbers and e-mail address of the corresponding author should be listed on the title page. Grant information and other sources of support should also be included on the Title page. Individuals who contributed to the preparation of the manuscript but do not fulfil the authorship criteria should be acknowledged in the title page.

Main Document Abstract

All manuscripts should be accompanied an abstract. A structured abstract is required with original articles and it should include the following subheadings: Background/Aims, Material and Methods,

Results and Conclusion. A structured abstract is not required with review articles and case reports. The abstract should be limited to 250 words for original articles and review articles and 150 words for case reports.

Keywords

Each submission should be accompanied by 3 to 5 key words which should be picked from the Medical Subject Headings (MeSH) list (www.nlm.nih.gov/mesh/MBrowser.html).

Main Text

Original Articles: Acceptance of original papers will be based upon the originality and importance of the investigation. Turkish Journal of Gastroenterology encourages submission of widely readable clinical studies. The journal does not consider animal experiments for evaluation and only prospective or retrospective clinical studies are evaluated as original papers.

Original Articles should be structured with Introduction, Materials and Methods, Results and Discussion subheadings. The number of references cited should not exceed 35 and the main text should be limited to 4000 words. An original article can be signed by maximum 6 authors unless it is a multi-center study or that it required extensive labour.

Introduction: Provide background information that will orient the general reader.

Materials/Patients and Methods: Materials/Patients and Methods: Provide a level of detail such that another investigator could repeat the work for methods that are used without significant modification. Citation of the original work will suffice. For reports of research using human subjects, state that informed consent was obtained from each patient and that institutional ethic committee approval was obtained.

State if informed consent was obtained from each patient and that ethic committee approval was obtained.

Results: Use tables and figures for better understanding. Please refer to the instructions before uploading images to the website.

Discussion: Discuss your results by citations; avoid discussion of other related works. Do not engage in a literature review.

Case Reports: Turkish Journal of Gastroenterology encourages submission of original and interesting case series. Single case reports are not considered for evaluation and publication; however, submission of single case reports in the letter to the editor format is possible and encouraged.

The main text of Case Reports should be limited with 1200 words and should be structured with the following subheadings; Introduction, Case Presentation and Discussion. The maximum number of references cited in a case report should be 10. A case report can be signed by maximum 5 authors unless the report entails a rare disease or condition with a cohort or multi-center.



Review Articles: Mainly, invited reviews on specific topics are published. In exceptional cases, non-invited reviews may be considered for publication. Individuals interested in writing a review article must correspond with the Editorial Office regarding the topic before submitting the entire manuscript. The subheadings of the review articles should be planned by the authors. However, each review article should include a "Conclusion" section. The main text of review articles should be limited with 5000 words. The number of references cited should not exceed 50.

Editorials: Invited brief editorial comments on selected articles are published in The Turkish Journal of Gastroenterology. Editorials should not be longer than 1000 words excluding references.

Letter to the editor: Letters to the editor, containing case reports or brief reports of studies should not be longer than 400 words excluding references. Letters should include no more than 5 references.

Invited Letters to the Editor: Letters related to articles published in recent issues of the Turkish Journal of Gastroenterology or to topics of gastroenterology are welcomed and will be considered for publication. A publication fee will not be requested for the letters in this category.

- Letters to the editors should be sent within 6 months of publication of the commented article. Should not be longer than 400 words excluding references. Commented article should be cited as a reference. Letters should include no more than 5 references.
- Letters to the editor, containing case reports or brief reports of studies should not be longer than 400 words excluding references. Letters should include no more than 5 references.

All acronyms and abbreviations used in the manuscript should be defined at first use, both in the abstract and the main text. The abbreviation should be provided in parenthesis following the definition.

Statistical analysis should be performed in accordance with guidelines on reporting statistics in medical journals (Altman DG, Gore SM, Gardner MJ, Pocock SJ. Statistical guidelines for contributors to medical journals. Br Med J 1983: 7; 1489-93.). Information on the statistical analysis process of the study should be provided within the main text.

When a drug, product, hardware, or software mentioned within the main text product information, including the name of the product, producer of the product, city of the company and the country of the company should be provided in parenthesis in the following format: "Discovery St PET/CT scanner (General Electric, Milwaukee, WI, USA)"

All references, tables and figures should be referred to within the main text and they should be numbered consecutively in the order they are referred to within the main text.

Limitations, drawbacks and shortcomings of original articles should be mentioned in the "Discussion" section before the conclusion paragraph.

References

References should be numbered consecutively in the order they are referred to within the main text and all references listed in the reference list should be referred to within the main text in parenthesis. Style and punctuation of each reference in the reference list should be in accordance with the examples listed below;

Standard journal article: Journal titles should be abbreviated in accordance with journal abbreviations used in Index Medicus (for journal abbreviations consult List of Journals indexed for MEDLINE published annually by NLM at http://www.nlm.nih.gov/tsd/serials/ lji.html). When there are six or fewer authors, all authors should be listed. If there are seven or more authors, first 3 should be listed, followed by "et al.". A list of authors should be followed by the full title of the article, journal title, year, volume and page numbers.

Example: Mittal RK, Holloway RH, Penagini R, et al. Transient lower esophageal sphincter relaxation. Gastroenterology 1995; 109: 601-10.

Books:

Chapter in a book: Sherry S. Detection of thrombi. In: Strauss HE, Pitt B, James AE, editors. Cardiovascular Medicine. St Louis: Mosby; 1974.p. 273-85.

Personal author(s): Cohn PF. Silent myocardial ischemia and infarction. 3rd ed. New York: Marcel Dekker; 1993.

Editor (s), compiler(s) as author: Norman IJ, Redfern SJ, editors. Mental health care for elderly people. New York: Churchill Livingstone; 1996.

Conference paper: Bengisson S. Sothemin BG. Enforcement of data protection, privacy and security in medical informatics. In: Lun KC, Degoulet P, Piemme TE, Rienhoff O, editors. MEDINFO 92. Proceedings of the 7th World Congress on Medical Informatics; 1992 Sept 6-10; Geneva, Switzerland. Amsterdam: North-Holland; 1992. P. 1561-5.

Scientific or technical report: Smith P. Golladay K. Payment for durable medical equipment billed during skilled nursing facility stays. Final report. Dallas (TX) Dept. of Health and Human Services (US). Office of Evaluation and Inspections: 1994 Oct. Report No: HHSIGOE 169200860.

Dissertation: Kaplan SI. Post-hospital home health care: the elderly access and utilization (dissertation). St. Louis (MO): Washington Univ. 1995.

Article in electronic format: Morse SS. Factors in the emergence of infectious diseases. Emerg Infect Dis (serial online) 1995 Jan-Mar (cited 1996 June 5): 1(1): (24 screens). Available from: http://www.cdc.gov/ncidodlElD/cid.htm.



Tables

Tables should be included in the main document and should be presented after the reference list. Tables should be numbered consecutively in the order they are referred to within the main text. A descriptive title should be provided for all tables and the titles should be placed above the tables. Abbreviations used in the tables should be defined below the tables by footnotes (even if they are defined within the main text). Tables should be created using the "insert table" command of the word processing software and they should be arranged clearly to provide an easy reading. Data presented in the tables should not be a repetition of the data presented within the main text but should be supporting the main text.

Figures and Figure Legends

Figures, graphics and photographs should be submitted as separate files (in TIFF or JPEG format) through the submission system. The files should not be embedded in a Word document or the main document. When there are figure subunits, the subunits should not be merged to form a single image. Each subunit should be submitted separately through the submission system. Images should not be labelled (a, b, c, etc.) to indicate figure subunits. Thick and thin arrows, arrowheads, stars, asterisks and similar marks can be used on the images to support figure legends. Like the rest of the submission, the figures too should be blind. Any information within the images that may indicate an individual or institution should be blinded. The minimum resolution of each submitted figure should be 300DPI. To prevent delays in the evaluation process all submitted figures should be clear in resolution and large in size (minimum dimensions 100x100 mm)

Figure legends should be listed at the end of the main document.

Once a manuscript is accepted for publication it will be provided with a registered DOI number following the acceptance decision. Manuscripts accepted for publication by the Turkish Journal of Gastroenterology will be published as ahead of print articles prior to the printing date of their scheduled issue. Corresponding author will be provided with a PDF Proof by the publisher once the production process of an accepted manuscript is over. The publisher will request the corresponding author to list their correction requests if there are any and approve the publication of the manuscript.

PUBLICATION FEE

A non-refundable charge of 499 USD (1215 TL or 435 Euro) for each accepted manuscript must be paid by the author(s) to the Turkish Society of Gastroenterology (Türk Gastroenteroloji Derneği) (Bank account: Türkiye Halk Bankası, Emek Branch Office). The journal will supply all publication expenses including copy-editing service and statistician's endorsement through these funds.

Account numbers:

Turkish Lira (TL):

IBAN CODE: TR88 0001 2009 4010 0016 0000 63

EURO (€):

IBAN CODE: TR60 0001 2009 4010 0058 000112

SWIFT CODE:

TRHBTR2A

US Dollars (\$)

IBAN CODE: TR87 0001 2009 4010 0058 000111

SWIFT CODE: TRHBTR2A

Payment receipts should be submitted with the manuscript during submission. In case of acceptance of a manuscript that contains colour illustrations, an additional fee of 50TL (25USD, 12) is requested to be paid to the same bank account.

PERMISSIONS AND REPRINTS

Permissions for reproduction of materials published and reprints in the Turkish Journal of Gastroenterology should be requested from the editorial office at tgd@tgd.org.tr.

INSTRUCTIONS FOR AUTHORS

Instructions for authors are published in the journal pages and could be accessed at the web site of the journal www.turkjgastroenterol.org.

The journal is printed on an acid-free paper.



Original Articles

- **1** Defecation patterns of the infants mainly breastfed from birth till the 12th month: Prospective cohort study *Aysu Duyan Çamurdan, Ufuk Beyazova, Seçil Özkan, Vildan Taylan Tunç*
- 6 Epidemiological shift of hepatitis A in central Adana, Turkey Emre Alhan, Banu Kozanoğlu, Gökhan Tümgör, Ümit Çelik, Akgün Yaman, Nafiz Bozdemir
- 9 Investigation of right lobe hepatic vein variations of donor using 64-detector computed tomography before living donor liver transplantation

Tuğçe Özlem Kalaycı, Ramazan Kutlu, Şebnem Karasu, Sezai Yılmaz

- 15 Neutropenia and viral load decline during treatment of hepatitis C virus genotype-4 Aliaa Amer, Fatma Shebl, Moutaz Derbala, 2
- 20 Evaluation of increased subclinical atherosclerosis risk with carotid intima-media thickness and pulse wave velocity in inflamatory bowel disease Erhan Alkan, Mustafa Serkan Karakaş, Bülent Yıldırım
- 26 Evaluation of immunity status to routine vaccination in pediatric liver transplant candidates Seyed Mohsen Dehghani, Mohammad Ali Shakiba, Maziyar Ziaeyan, Mohammad Hadi Imanieh, Mahmood Haghighat, Majid Sedaghat, Abdolvahab Alborzi, Seyed Ali Malek-Hosseini
- 32 Advanced oxidation protein products, total thiol levels and total oxidant/antioxidant status in patients with nash Mevlut Başkol, Kıymet Dolbun Seçkin, Gülden Başkol
- **38 Role of argon plasma coagulation in management of bleeding GI tumors: evaluating outcomes and survival** Nirav Thosani, Bhavana Rao, Yezaz Ghouri, Sachin Batra, Gottumukkala Raju, Mehnaz Shafi, Sushovan Guha
- **43 Effects of N-acetylcysteine on liver remote injury after skeletal muscle ischemia reperfusion in rats** Ashrafzadeh Takhtfooladi Mohammad, Jahanshahi Gholamreza, Jahanshahi Amirali, Sotoudeh Amir, Samiee Amlashi Omidreza, Allahverdi Amin
- **48** Is gastroesophageal reflux contribute to the development chronic cough by triggering pulmonary fibrosis Oğuzhan Aksu, Necla Songür, Yıldıran Songür, Önder Öztürk, Ali Kudret Adiloğlu, Nilgün Kapucuoğlu, Mete Akın
- **54** The therapeutic results after laparoscopic hellers' myotomy and partial fundoplication for achalasia *Kamil Gülpınar, Haydar Celasin, Ulas Sözener, Ahmet Türkcapar*
- **59 QT interval changes and reversibility of QT dispersion in patients with acute pancreatitis** Mehmet Sait Buğdacı, Ali Tüzün, Harun Koca, Turhan Çavusoğlu, Ümit Akyüz, Hakan Şentürk
- 63 The relationship between insülin resistance, metabolic syndrome and nonalcoholic fatty liver disease in non-obese non-diabetic Turkish individuals: A pilot study Gülbanu Erkan, Irmak Sayin, Fatma Betül Polat, Ahmet Çorakçı, Gökçe Kaan Ataç, Halil Değertekin
- **69** Temporary placement of a paclitaxel or rapamycin-eluting stent is effective to reduce stenting induced inflammatory reaction and scaring in benign cardia stricture models Lin Wang, Zhu Yue-Qi, Cheng Ying-Sheng, Cui Wen-Guo, Chen Ni-Wei
- 75 Comparison of FISH, RFLP and agar dilution methods for testing clarithromycin resistance of Helicobacter pylori

İhsan Hakkı Çiftci, Meltem Uğraş, Gürsel Acartekin, Gulşah Aşık, Birol Şafak, Fatma Hüsniye Dilek



- 81 The role of interleukin-1 gene polymorphisms and Helicobacter pylori in gastroesophageal reflux disease Gülhan Akçil, İbrahim Doğan, Mustafa Cengiz, Evren Doruk Engin, Mehmet Doğan, Selahattin Ünal, Meltem Yalınay Çırak, Ayşe Dursun
- **86 Effect of 3-aminobenzamide on perforation an experimental colitis model** Ebru Menekse, Sezai Aydın, Aylin Sepici Dinçel, Abdullah Eroğlu, Mete Dolapçı, Osman Yıldırım, Ömer Cengiz
- 92 Carotid intima-media thickness and flow-mediated dilation in obese children with non-alcoholic fatty liver disease
 - Emel Torun, Sinem Aydın, Selim Gökçe, İlker Tolga Özgen, Tuğul Dönmez, Yaşar Cesur
- **99 Comparison of standard and standard plus vitamin E therapy for Helicobacter pylori eradications in children** Gökhan Tümgör, Masallah Baran, Murat Çakır, Hasan Ali Yüksekkaya, Sema Aydoğdu
- 104 Anatomic variations of the celiac trunk and hepatic arterial system with digital subtraction angiography Ragıba Zagyapan, Ayla Kürkçüoğlu, Ahmet Bayraktar, Can Pelin, Cüneyt Aytekin
- 110 Clinical outcomes of nonvariceal upper gastrointestinal bleeding in Kosova Skender Telaku, Bledar Kraja, Gentiana Qirjako, Skerdi Prifti, Hajrullah Fejza
- 116 Copper excess in liver HepG2 cells interferes with apoptosis and lipid metabolic signaling at the protein level

Liu Yu, Yang Huarong, Song Zhi, Gu Shaojuan

- 122 NOD2/CARD15 gene influences disease behaviour but not IBD susceptibility in a Moroccan population Nadia Serbati, Wafaa Badre, Brehima Diakite, Sellama Nadifi
- 129 Characterization of de novo colonic stricture due to Crohn's disease Metin Başaranoğlu, Abdurrahim Sayılır, Mahmut Yüksel, Hakan Yıldız, Burak Suvak, Nesrin Turhan, Bilge Tunç, Yasemin Özin
- 133 Evaluation of concentrations of pro/anti-inflammatory cytokines after complication-free ECRP in cholangiocarcinoma

Kemal Yıldız, Ali Tüzün İnce, Venkatanarayana Gangarapu, Mehmet Sait Buğdacı, Birol Baysal, Yusuf Kayar, Ahu Sarbay Kemik, Hakan Şentürk

138 Fatty liver disease might increase the risk of abdominal operation in patients with fatty liver and the prevalence of cancer in first-degree relatives

Metin Başaranoğlu, Billur Canbakan, Kemal Yıldız, Bahadır Ceylan, Birol Baysal, Ömer Uysal, Hakan Şentürk

- 142 Relation between serum quantitative HBsAg, ALT and HBV DNA levels in HBeAg negative chronic HBV infection Özgür Günal, Şener Barut, İlker Etikan, Fazilet Duygu, Umut Tuncel, Mustafa Sünbül
- 147 Serum peptidome patterns of hepatocellular carcinoma based on magnetic bead separation and mass spectrometry analysis

Li Ke, He Wei-Hua, Fan Nai-Jun, Gao Chun-Fang, Zhao Guang, Sun Gao-Bin, Zheng Guo-Bao

- I53 Endoscopic diagnosis and treatment of calcifying fibrous tumors Qiang Shi, Mei-dong Xu, Tao Chen, Yun-shi Zhong, Ping-hong Zhou, Hai-fu Wu, Li-qing Yao
- 157 Diagnosis and treatment of *Helicobacter pylori* for peptic ulcer bleeding in clinical practice factors associated with non-diagnosis and non-treatment, and diagnostic yield in various settings *Lee Guan Lim, Khek Yu Ho*, *Jimmy BY So, Christopher JL Khor, Li Lin Lim, Pui Li Teoh, Khay Guan Yeoh*



- 162 Laparoscopic distal pancreatectomy for benign or borderline malignant pancreatic tumors Jun Chul Chung, Hyung Chul Kim, Ok Pyung Song
- 167 A comparison of the effects of infliximab, adalimumab, and pentoxifylline on rats with non-alcoholic steatohepatitis

Mustafa Yalcin, Mesut Akarsu, Aslı Celik, Ozgul Sagol, Sunay Tunali, Ozge Ertener, Göksel Bengi, Hale Akpinar

- 173 Diagnosis and treatment of *Helicobacter pylori* for peptic ulcer bleeding in clinical practice factors associated with non-diagnosis and non-treatment, and diagnostic yield in various settings *Lee Guan Lim, Khek Yu Ho , Jimmy BY So, Christopher JL Khor, Li Lin Lim, Pui Li Teoh, Khay Guan Yeoh*
- 176 Relationship between HER-, COX-, p53 and clinicopathologic features in gastric adenocarcinoma. Do these biomarkers have any prognostic significance? Nesrin Ugraş, Gonca Özgün, Gökhan Ocakoğlu, Ömer Yerci, Ersin Öztürk
- **182** A retrospective study on endoscopic missing diagnosis of colorectal polyp and its related factors Lou Guo-chun, Yang Jian-min, Xu Qi-shun, Huang Wei, Shi Shu-qing

Case Reports

- **187 Complete biliary obstruction without jaundice due to an anatomic variation** Bülent Ödemiş, Aydın Şeref Köksal, Serkan Torun, Mehmet Yurdakul, Ertuğrul Kayaçetin
- **191 Limited form of wegener's granulomatosis in a patient with Crohn's disease. A case report** Raida Ben Salah, Faten Frikha, Mouna Snoussi, Masmoudi Abderrahmen, Yosr Hentati, Zeineb Mnif, Hamida Turki, Zouhir Bahloul
- 196 An ileal duplication cyst manifested as an ileocolic intussusception in an adult Hyun-Soo Kim, Ji-Youn Sung, Won Seo Park, Youn Wha Kim
- **199** An unusual cause of recurrent pancreatitis: A gastric duplication cyst with an accessory pancreatic lobe Aysel Türkvatan, Ayşe Erden, Mehmet Akif Türkoğlu, Erdal Birol Bostancı, Selçuk Dişibeyaz, Erkan Parlak
- **203 Retraction of the main papilla toward the biliary system in patients with primary sclerosing cholangitis** Erkan Parlak, Aydın Şeref Köksal, Selçuk Dişibeyaz, Bahattin Çiçek, Bülent Ödemiş, Nurgül Şaşmaz, Burhan Şahin
- 206 A case of entecavir resistance which is developed after complete viral suppression during entecavir treatment for nucleoside-naive chronic hepatitis B

Ümit Bilge Doğan, Agah Bahadır Öztürk, Mustafa Salih Akın, Serkan Yalaki, Murat Sayan

- 210 Iliac arteriovenous fistula presenting with ascites Yunus Keser Yılmaz, Mehmet Çelikbilek, Savaş Sarıkaya, Aylin Okur, Asuman Çelikbilek, Tugay Atalay, Lütfi Akyol, Nagehan Sözen Gencer, Serkan Çelik, Hasan Ekim
- 213 A rare cause of gastrointestinal bleeding, "GANT" Fuat İpekçi, Ömer Engin, Yahya Çapkis, Demet Etit
- **216** A very rare cause of acute pancreatitis: Berardinelli-Seip congenital lipodystrophy Ali İşlek, Ersin Sayar, Aygen Yılmaz, Özgür Duman, Reha Artan
- **220** Hemosuccus pancreaticus following Parathyroidectomy for Primary parathyroid adenoma Wu Wenming, Yang Yunsheng, Sun Gang, Cai Fengchun, Yan Bin



223 Liver abscesses with venous extension - rare complication of a common problem Hira Lal, Anuj Thakral, Manohar Lal Sharma, Tarun Kumar

Letters to the Editor

- **229** Gastric cancer with bone marrow invasion presenting as severe thrombocytopenia Mladen Mimica, Monika Tomić, Emil Babić, Maja Karin, Milenko Bevanda, Darko Alfirević, Đani Godler, Dragana Karan
- **231** Plaster ingestion for suicidal attempt: A rare cause of gastric bezoar Hamed Ghoddusi Johari, Shima Eskandari
- 233 Acute colitis presenting with hematochezia in a patient with chronic myeloid leukemia during dasatinib therapy Ahmet Emre Eskazan, İbrahim Hatemi, Seniz Öngören Aydın, Muhlis Cem Ar, Teoman Soysal
- **234** Pyloric gland type adenoma including intramucosal carcinoma focus of gallbladder *Reşit Doğan Köseoğlu, Namık Özkan, Şener Barut, Fatma Markoç*
- **237 Hepatic portal venous gas associated with hemorrhagic gastroduodenal ulcers** Youn Jung Choi, Won Moon, Seun Ja Park, Moo In Park, Sung Eun Kim
- 239 Perianal basal cell carcinoma: An uncommon localization Hakan Buluş, Ömer Akyürek, Erdem Akbal, Alper Yavuz, Altan Aydın, Gülçin Şimşek
- 241 Percutaneus endoscopic gastrostomy in a patient with hemophilia A Tomoko Koide, Mizue linuma, Eiji Sakai, Eiji Yamada, Takuma Higurashi, Hidenori Ohkubo, Hiroshi Iida, Kunihiro Hosono, Hiroki Endo, Takashi Nonaka, Koji Fujita, Hirokazu Takahashi, Masato Yoneda, Ayumu Goto, Tomonori Ida, Akihiko Kusakabe, Atsushi Nakajima, Shin Maeda, Eiji Gotoh, Masahiko Inamori
- 242 Wide spectrum of neuroendocrine differentiation in identical appearing colon polyps: A report of 2 mixed endocrine-glandular polyps Nirav Thosani, Bhavana Rao, Atilla Ertan, Sushovan Guha
- **244** Synchronous squamous cell carcinoma in the esophagus and stomach: A case report Lei Shi, Fu-jian Liu, Qiu-hong Jia, Hang Guan, Zhao-jiong Lu
- **246** A rare case report of A solitary gastric Peutz-Jeghers type polyp Lei Shi, Fu-jian Liu, Qiu-hong Jia, Hang Guan, Zhao-jiong Lu
- 249 Aneurysm of the dorsal pancreatic artery associated with celiac artery occlusion Aysel Türkvatan, Mehmet Akif Türkoğlu, Gökhan Yüce
- 250 An unusual cause of esophageal ulcer; sertraline hydrochloride Muhammed Sait Dağ, İrfan Koruk, Musa Aydınlı, Hakan Çam, Zeynel Abidin Öztürk, Abdurrahman Kadayıfçı
- 252 Selective internal radiotherapy for hepatic epithelioid hemangioendothelioma Erdal Birol Bostancı, Kerem Karaman, Nesrin Turhan, Tahsin Dalgıç, İlter Özer, Ciğdem Soydal, Özlem Küçük, Rıza Sarper Ökten
- **254 Embryonal rhabdomyosarcoma of the common bile duct and porta hepatis in an infant: A rare presentation** Nesrin Ugraş, Ulviye Yalçınkaya, Betül Sevinir, Remzi Emiroğlu
- **256** Synchronous occurance of adenocarcinoma and gastrointestinal stromal tumor of the stomach *Kamil Gülpınar, Erpulat Öziş, Süleyman Özdemir, Atila Korkmaz*



258 Portal hypertension and intrahepatic cholestasis in primary amyloidosis Erkan Çağlar, Gülşen Özbay, Hakan Kalyon, Abdullah Sonsuz 260 A case of tuberculous colitis mimicking Crohn's disease Ümit Bilge Doğan, Mustafa Salih Akın, Serkan Yalaki, Pelin Demirtürk 262 A metastatic melanoma of the small intestine diagnosed by singleballoon enteroscopy Kaori Suzuki, Keiko Akimoto, Nobutaka Fujisawa, Shigeru Koyama, Akisa Tsunemi, Michio Tanaka, Yusuke Sekino, Hiroshi lida, Takashi Nonaka, Atsushi Nakajima, Shin Maeda, Eiji Gotoh, Masahiko Inamori 264 Parsonage-Turner syndrome and inflammatory bowel disease: A possible physiopathological relationship Julio Plata Bello, Pablo Febles 266 Acute cholecystitis complicated by pylephlebitis Ferdane Sapmaz, İsmail Hakkı Kalkan, Sefa Güliter, Yasemin Karadeniz Bilgili 268 A rare cause of massive lower gastrointestinal bleeding; jejunal dieulafoy's lesion Bülent Çolak, Harun Erdal, Mehmet Arhan, Mehmet İbiş, Selahattin Ünal 270 Rectal bleeding from seeds impaction Adli Metussin, Muhamad Zulhairi Mohamad, Vui Heng Chong 274 Hepatitis B surface antigen seroconversion in HBeAg negative chronic hepatitis B patient during entecavir treatment Reskan Altun, Hüseyin Şahintürk, Gürhan Şişman, Bülent Baran 276 Esophageal squamous papilloma in a child Meltem Uğraş, Ferda Özkan, Ayça Vitrinel, Gülden Yılmaz, Cengiz Pata 278 Clinicopathological dissociation in isolated esophageal eosinophilia Özlem Yılmaz, Hacer İlbilge Ertoy Karagöl, Erdem Topal, Aysel Ünlüsoy Aksu, Ödül Eğritas, İpek Işık Gönül, Arzu Bakırtaş **280** Steroid treatment of protracted cholestatic hepatitis A in a child with β -thalassemia Selim Gökçe, Funda Çenesiz, Ezgi Özalp Akın 282 Esophageal gastrointestinal autonomic nerve tumor Ali Çelik, Ülkü Yazıcı, Alkın Yazıcıoğlu, Pınar Bıçakçıoglu, Yetkin Ağackıran, Nurettin Karaoglanoglu **284** Neuroendocrine/squamous gastric collision tumor: A rare entity Burçak Erkol, Metin Tilki, Nil Comunoğlu, Bala Başak Öven Ustaalıoğlu, Fügen Aker, Ali Sürmelioğlu, Ferhat Telli, Cengiz Gemici, Zeynep Gamze Kılıçoğlu, Atakan Yeşil 287 Osteoblastic metastasis from signet ring cell gastric cancer in a young male Fatih Ermis, Melih E Erkan, Fahri H Besir, Murat Oktay, Ali Kutlucan, Yusuf Aydın 289 Malignant duodenocolic fistula diagnosed by endoscopy Murat Taner Gülşen **291** Ischemic gastritis Akito Oshima, Kunihiro Hosono, Shinya Ito, Yusuke Sekino, Hiroshi lida, Takashi Nonaka, Shoji Yamanaka, Atsushi Nakajima, Shin Maeda, Eiji Gotoh, Masahiko Inamori 293 A juxtapapillary windsock diverticulum connected with the third portion of the duodenum via a natural orifice Ferdane Sapmaz, İsmail Hakkı Kalkan, Yasemin Karadeniz Bilgili, Sefa Güliter



295 Different treatment choice for first-line treatment of *Helicobacter pylori* in an area with a high antibiotic resistance Sebahat Başyiğit, Ayse Kefeli, Abdullah Özgür Yeniova, Metin Uzman, Yaşar Nazlıgül, Bora Aktaş 297 Malignant melanoma of the stomach in an elderly patient Erdem Çubukçu, Ömer Fatih Ölmez, Kanat Özkan, Murat Pekgöz, Nesrin Uğraş, , Adem Deliqönül, Osman Manavoğlu 297 Uncurable duodenal bulb ulcer-may be duodenal bulb cancer Yi Liu, Zhe Shen, Chaohui Yu, Youming Li 299 An unusual presentation of unresectable gastric cancer in a young woman, treated with palliative endoscopic treatment with triple metal stents Dario Raimondo, Emanuele Sinagra, Tiziana Facella, Francesca Rossi, Simona Di Caro, Massimiliano Spada, Guido Martorana, Vincenzo Mastrella, Ennio La Rocca **302** Submucosal hematoma of the esophagus due to fish bone ingestion Mehmet Aslan, Yılmaz Çelik, Ahmet Cumhur Dülger, Şehmus Ölmez, Özgür Kemik, Enver Aytemiz, Mehmet Selim Demir, Mehmet Taşdemir, Alpaslan Yavuz 304 Endoscopic foreign body retrieval using laparoscopic shears after gastrostomy Kunihiro Shinjo, Koichi Sato, Takashi Tada, Hiroshi Maekawa, Mutsumi Sakurada, Hajime Orita, Tomoaki Ito, Masayuki Saita, Kiichi Sugimoto **306** Phlebosclerotic colitis with fecal bezoar Hsieh Ming-Chih, Chan Wing P. **308** Villous adenoma in gallbladder volvulus: A rare coincidence Ayşe Nur Gönen, Zeynep Özkan, Seyfi Emir, Bekir Sarıcık, Gülçin Cihangiroğlu, Fatih Mehmet Yazar, Burhan Hakan Kanat **310** A subcutaneous hydatid cyst Güner Çakmak, Fatih Altıntoprak, Yasemin Gündüz, Enis Dikicier, Gökhan Akbulut **311** A rare cause of bile duct obstruction in adolescence: Neuroendocrine tumor Orcun Yalav, Abdullah Ülkü, Haluk Demiryürek, Figen Doran 313 Late dysphagia due to cervical plate Serkan Doğan, Mehmet Çelikbilek, Ali Kurtsoy, Ömer Özbakır, Mehmet Yücesov 314 An uncommon presentation of invasive lobular carcinoma of breast: An incidental finding after cholecsytectomy Saduman Adım Balaban, Elif Ülker Akyıldız, Nesrin Uğraş, Remzi Emiroğlu 316 Sclerosing mesenteritis (panniculitis) mimicking peritoneal tuberculosis Ben Miled, Abderraouf Khiari, Emna Ennaifer, Lotfi Hendaoui **318** Coincidence of celiac disease with sarcina infection Esra Karakuş, Ceyda Tuna Kırsaçlıoğlu 319 Air cholangiogram is not sufficent to detect common bile duct stones during ERCP Orhan Sezgin, Engin Altıntaş, Fehmi Ateş, Serkan Yaraş, Bünyamin Sarıtaş, Kasım Aydın **321** Aortoesophageal fistula (AEF): Fatal upper gastrointesinal haemorrhage Yi-hu Fang, Xue-liang Zhou, Ji-chun Liu **324** Endoscopic removal of fractured basket traction wire Mustafa Tahtacı, Mehmet İbiş, İrfan Koruk, Erkan Parlak